Forefoot Fractures

Brian Weatherford, MD

Illinois Bone and Joint Institute



Metatarsal Fractures

- Common injury
 - 35% of all foot fractures
- Most common foot injury in motorcycle trauma
- Direct or Indirect Mechanism
- 5th Metatarsal most common fracture site

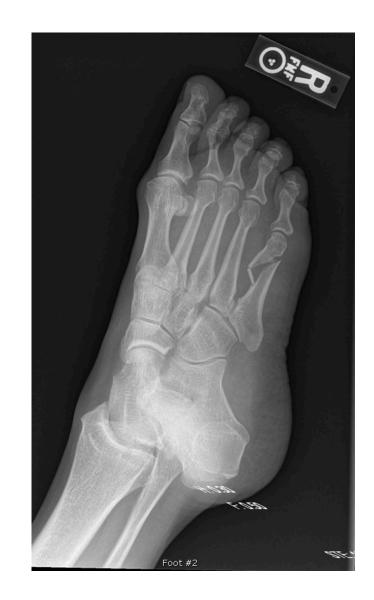



Metatarsal Fractures

- Majority of isolated fractures = nonoperative treatment
- Fracture location
 - Relative to metatarsal bone
 - Base
 - Shaft
 - Neck
 - Head
 - Relative to foot
 - First MT
 - Central MT (2-4)
 - Fifth MT

*Abbreviation MT=Metatarsal

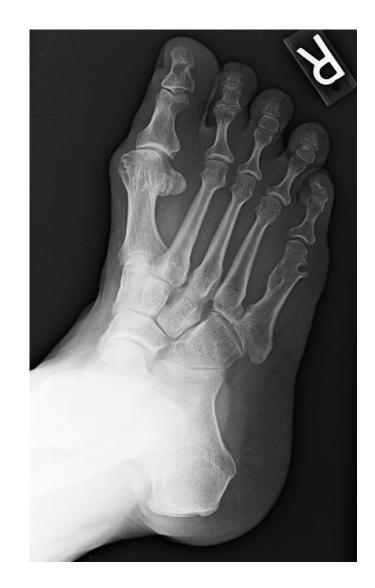



Classification

- Location: 8 = Foot, 7=Metatarsal
- Limited use in clinical practice
- Separate classification for 5th Metatarsal base fractures

Metatarsals 87

Bone: Foot, metatarsal 87

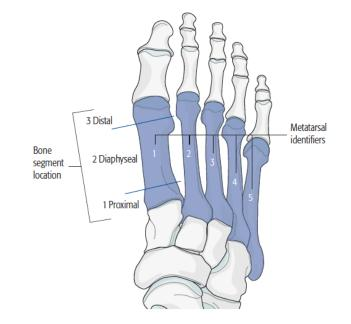

- \rightarrow The metatarsal bones are identified as follows: First metatarsal = 1, second metatarsal = 2, third metatarsal = 3, fourth metatarsal = 4, fifth metatarsal = 5.
- \rightarrow The metatarsal identifier is added (between two dots .__.) after the bone code.
- \rightarrow The bone segment location is then added.
- \rightarrow Example: Foot, third metatarsal, proximal end segment = 87.3.1

Meinberg EG, Agel J, Roberts CS, Karam MD, Kellam JF. Fracture and Dislocation Classification Compendium-2018. J Orthop Trauma. 2018 Jan;32 Suppl 1:S1-S170.

OA

First Metatarsal Fractures

- Rare
- 1.5% of MT fractures
- Shorter and Wider than other metatarsals
 - Preferred ray for push off
- Attachments
 - Tibialis Anterior: Plantar medial MT base
 - Elevation of MT base
 - Peroneus Longus: Plantar lateral MT base
 - Depression/Plantarflexion first MT head

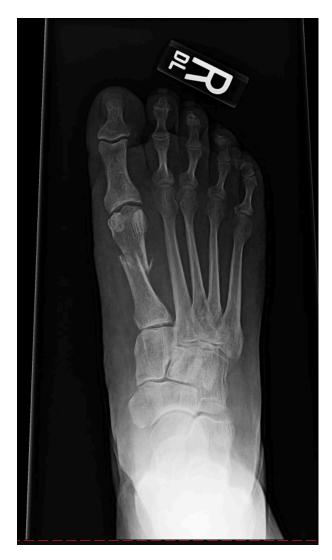



First Metatarsal Fractures

- Mechanism
 - Direct blow
 - Indirect: Rotational with fixed/plantarflexed foot
 - Rule out associated injuries → LISFRANC!
- Evaluation
 - Pain with push off
 - Neurovascular status
 - Hematoma or compartment syndrome
 - Avulsion of deep branch dorsalis pedis

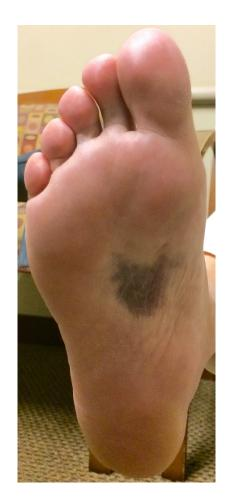

Plantar arch ecchymosis concerning for associated midfoot injury



First Metatarsal Fractures: Imaging

- AP, Oblique and Lateral X-rays
 - Weight bearing if possible
 - Physiologic stress
 - Stress view
 - Consider if patient unable to tolerate WB X-ray
- Advanced imaging
 - CT scan: Articular involvement
 - MRI: No clear indication

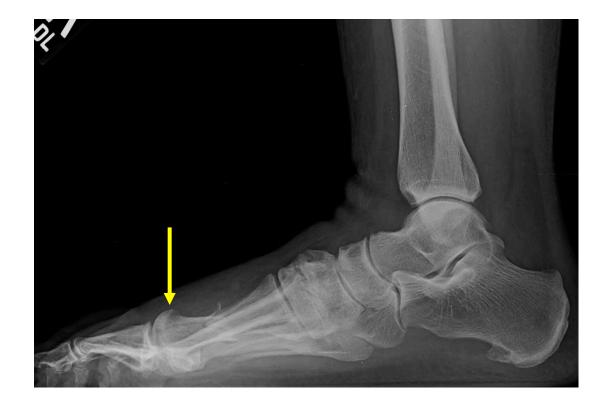

Weight bearing lateral view of first metatarsal fracture demonstrates angulation with dorsal displacement of metatarsal head Core Curriculum V5



First Metatarsal Treatment Options

- Isolated fractures
 - No defined amount of displacement or instability
 - Individualize based on patient factors
- Operative Indications
 - Absolute: Open
 - Relative:
 - Articular displacement
 - Associated with midfoot injury
 - Plantar displacement of MT head

TABLE 62-13 First Metatarsal Fractures Nonoperative Treatment	
Isolated fracture	Complex fractures of the forefoot/ midfoot
No instability on stress radiographs	Instability on stress radiographs
Minimal displacement	Plantar displacement of the metatar- sal head Open fractures

Schildauer TA, Coulibaly MO and Hoffman, MF. Fractures and Dislocations of the Midfoot In: Tornetta P, Ricci WM, eds. Rockwood and Green's Fractures in Adults, 9e. Philadelphia, PA. Wolters Kluwer Health, Inc; 2019. Table 62-13



First Metatarsal: Nonoperative Treatment

- Protected weightbearing x 4-6 weeks
- Cast vs Boot
- Some advocate for initial period of non-weight bearing (3-4 weeks)
 - Limited/no data to support this approach
- Advance activity at 4-6 weeks based on patient comfort and radiographic healing



First Metatarsal: Operative Treatment

- Fracture pattern
 - Simple/length stable
 - Percutaneous wires vs compression plating
 - Complex/length unstable
 - Open reduction and plating
- Soft tissue status
 - Crush injury, compartment syndrome, open fracture
 - Consider temporizing external fixator vs percutaneous wires

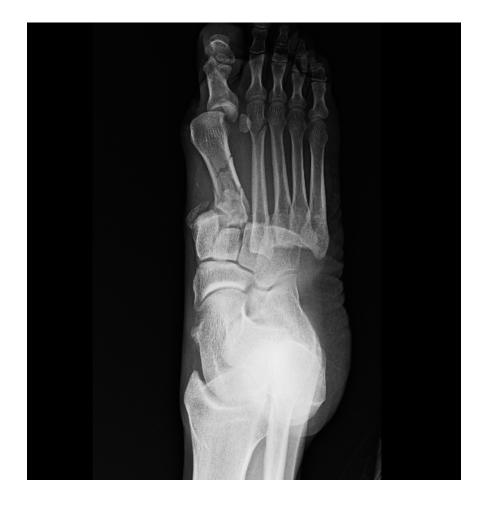



First Metatarsal Case Example

• Isolated closed injury. First metatarsal fracture associated with midfoot fracture dislocation and first MTP dislocation

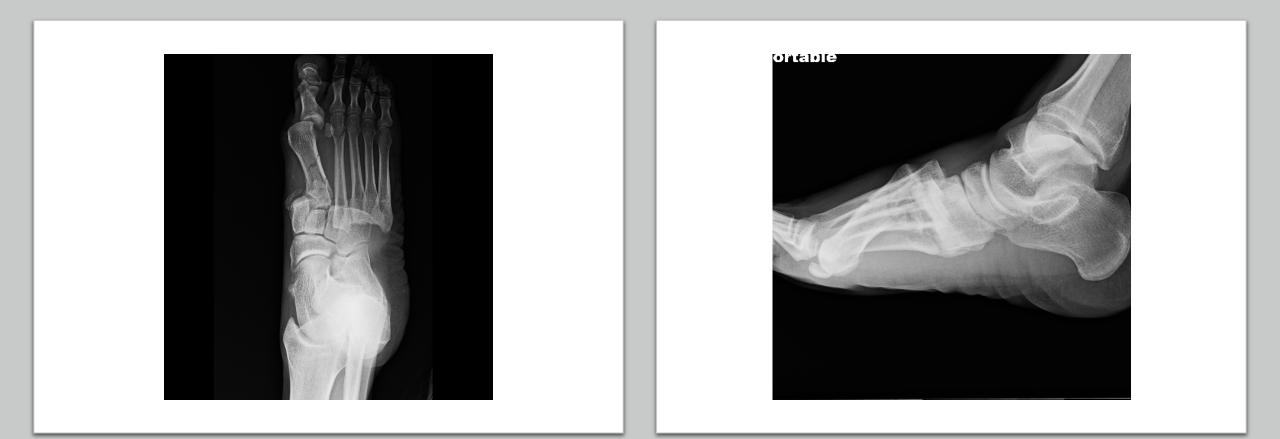

Case Example

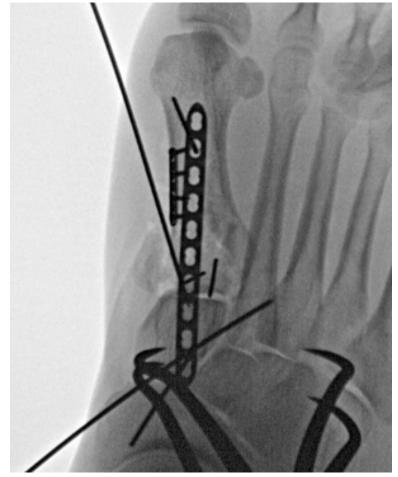

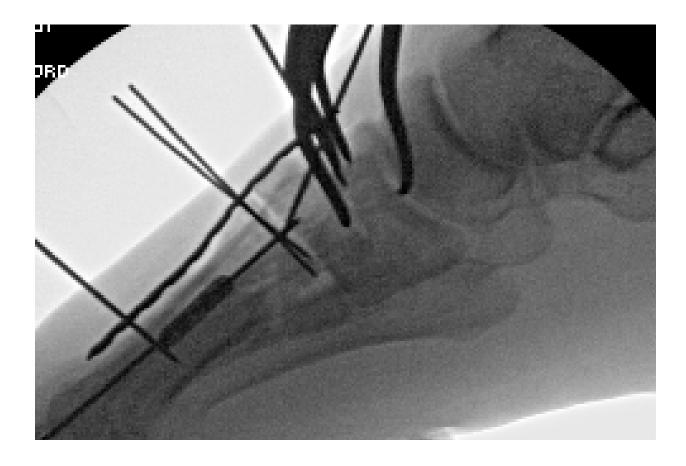



Case Example

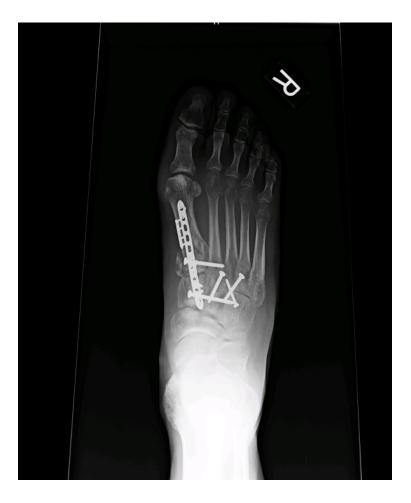

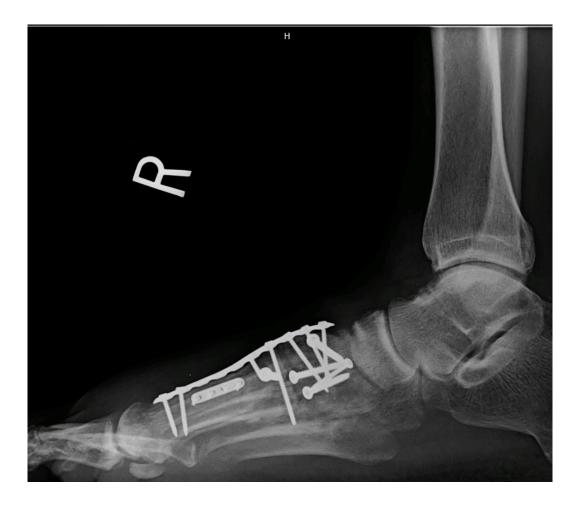



Central Metatarsal Fractures

- 10% of all MT fractures
- Contiguous
 - 3rd MT fracture associated with 2nd or 4th MT fracture 63% of the time
- Most common location for stress fracture

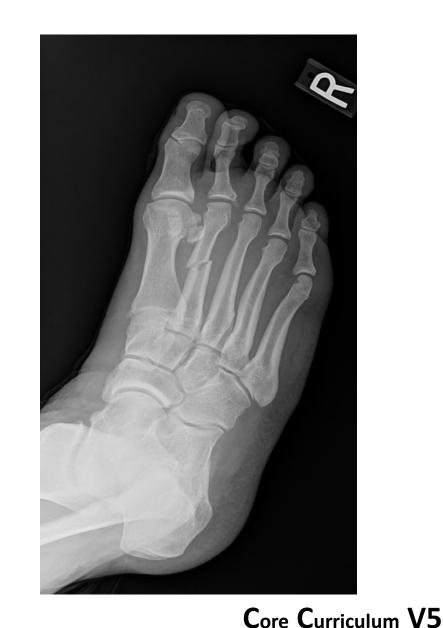



Central Metatarsal Fractures

- Mechanism
 - Direct blow
 - Indirect: Rotational with fixed/plantarflexed foot
 - Rule out associated injuries \rightarrow LISFRANC!
- Evaluation
 - Pain with push off
 - Neurovascular status
 - Hematoma or compartment syndrome
 - Avulsion of deep branch dorsalis pedis



Central Metatarsal Fractures: Imaging

- AP, Oblique and Lateral X-rays
 - Weight bearing if possible
 - Physiologic stress
- Advanced imaging
 - CT scan:
 - Articular involvement
 - Non-displaced/occult fractures
 - MRI:
 - Early detection of metatarsal stress fractures
 - Evaluation of associated ligamentous injuries
- *CT and MRI are not dynamic
 - They do not assess foot under physiologic stress

Non-weightbearing

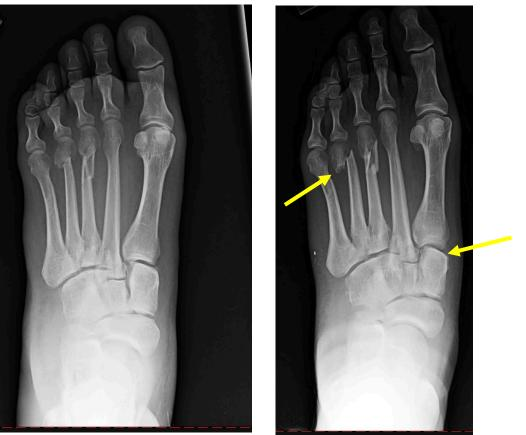

Weightbearing

Weight bearing X-rays demonstrate instability of the forefoot and previously missed midfoot instability Core Curriculum V5



Central Metatarsal Treatment Options

- **Operative Indications**
- Absolute: Open
- Relative indications
 - Articular displacement
 - Associated midfoot injury
 - Multiple displaced adjacent fractures
 - 10 degrees sagittal plane, 3-4 mm translation
 - No data to support these numbers
 - Individualize based on patient factors
 - *Plantar displacement of metatarsal head
 - Nonoperative treatment = painful metatarsalgia

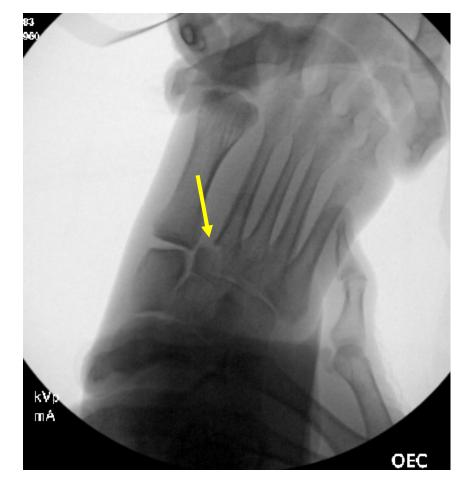

Second metatarsal base fracture associated with midfoot instability. Displacement on stress imaging. Core Curriculum V5



Central Metatarsals: Nonoperative Treatment

- Consider stress view for multiple adjacent fractures
- Weight bearing as tolerated
- Stiff soled shoe vs Boot
- Advance activity at 4-6 weeks based on patient comfort and radiographic healing



Central Metatarsals: Operative Treatment

• Fracture pattern

- Simple/length stable
 - Percutaneous wires vs compression plating
- Complex/length unstable
 - Open reduction and plating
- Soft tissue status
 - Crush injury, compartment syndrome, open fracture
 - Consider temporizing external fixator vs percutaneous wires

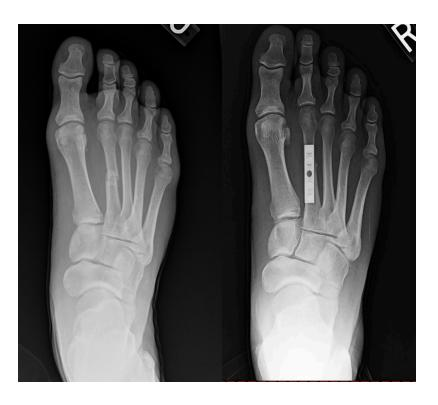



Case Example

21-year-old female with multiple injuries after motor vehicle collision. Right intra-articular displaced second and third metatarsal fractures as part of midfoot injury. Displaced 3rd and 4th metatarsal head/neck fractures



Case example

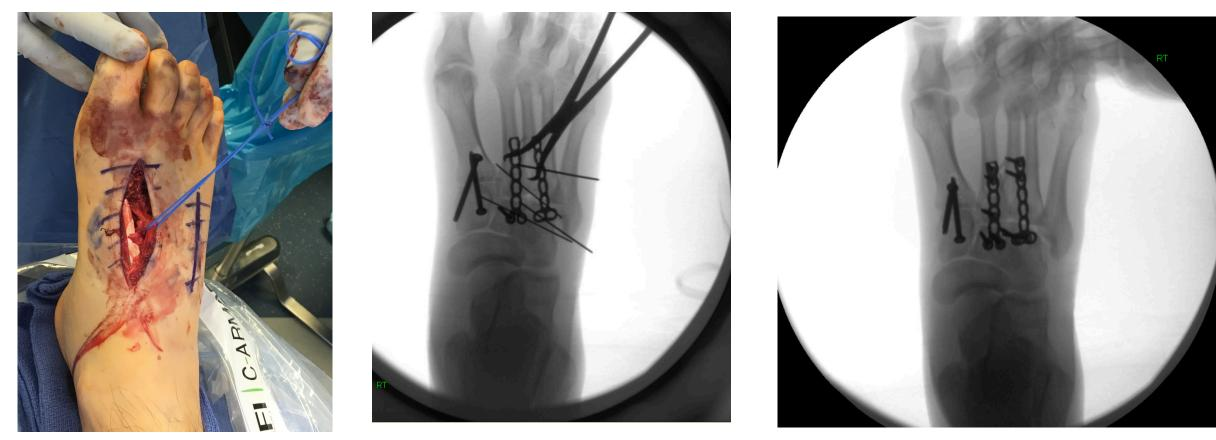

The metatarsal base fractures are addressed first through combined dorsomedial and dorsolateral approaches in combination with treatment of midfoot instability.



Core Curriculum V5

Case Example

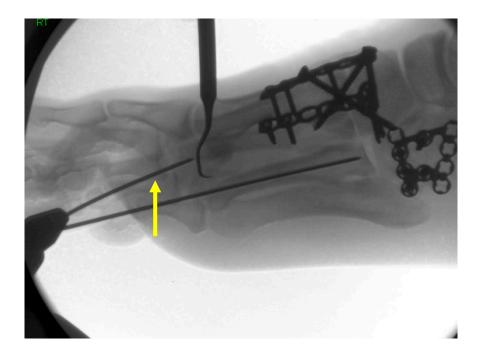

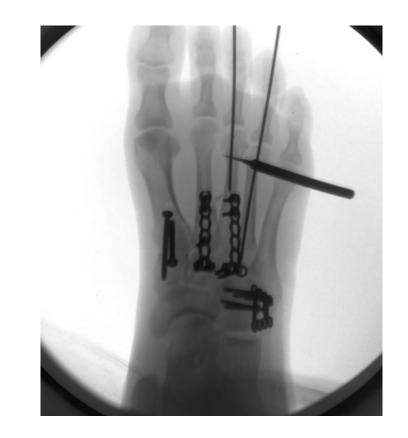

Percutaneous reduction of the metatarsal head and neck fractures. A dental pick can be used to manipulate the fragments. The Kirschner wire typically needs to engage the plantar proximal phalanx to achieve the appropriate starting point. Wires are removed at 6 weeks in the office.





Case Example

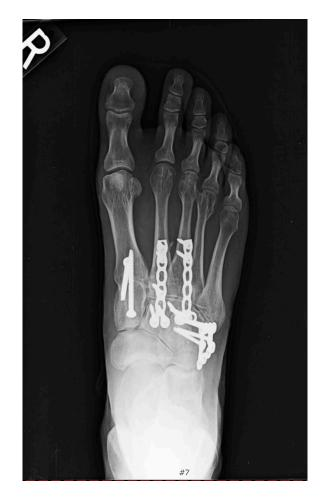

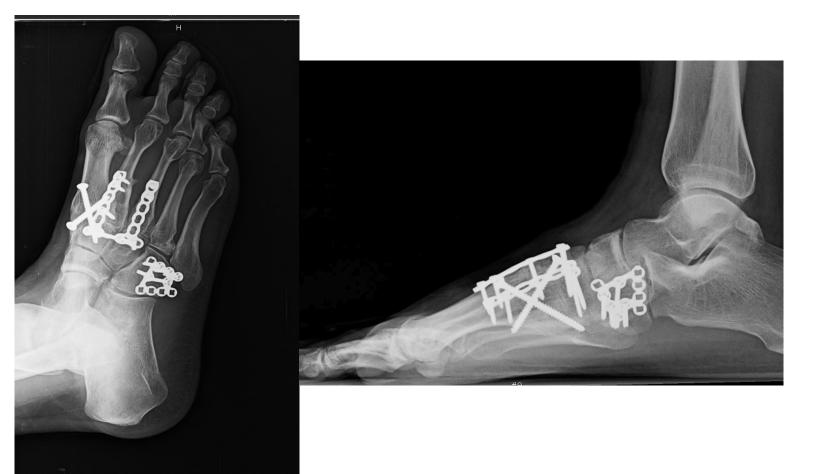





Fifth Metatarsal Fractures

- 68% of all metatarsal fractures
- Proximal (base) vs distal spiral fracture (dancer's fracture)
- Proximal metadiaphyseal = vascular watershed region
 - Increased risk of nonunion
- Commonly from indirect inversion mechanism

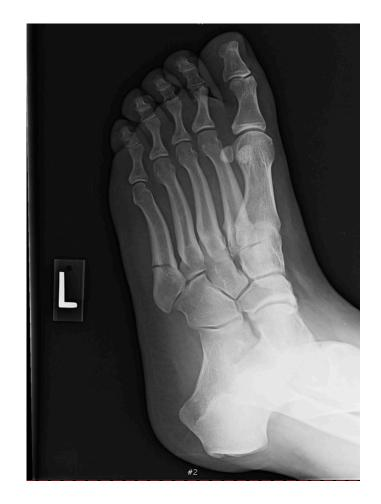



Fifth Metatarsal Base Fractures: Classification

- Zone 1: Avulsion fracture
 - Lateral band of plantar fascia
- Zone 2: Metaphyseal diaphyseal junction
 - "Jones" fracture
- Zone 3: Proximal shaft fracture
 - Stress fracture

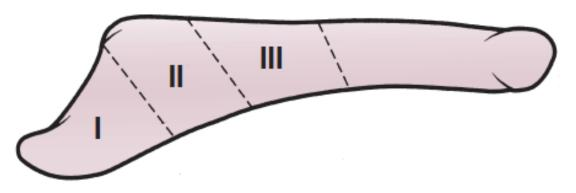

FIGURE 62-37 Three zones of proximal fifth metatarsal fracture. Zone 1: Avulsion fracture. Zone 2: Fracture at the metaphysealdiaphyseal junction. Zone 3: Proximal shaft fracture.

Schildauer TA, Coulibaly MO and Hoffman, MF. Fractures and Dislocations of the Midfoot In: Tornetta P, Ricci WM, eds. Rockwood and Green's Fractures in Adults, 9e. Philadelphia, PA. Wolters Kluwer Health, Inc; 2019. Figure 62-37

OA

Fifth Metatarsal Evaluation

- Rule out prodromal symptoms
 - Antecedent lateral foot pain prior to fracture
 - Mechanism of injury?
 - Fracture without acute injury?
 - Differentiate stress fracture versus acute injury
- Assess for Cavovarus deformity
 - Increased load on fifth metatarsal
 - Increased risk of failure with nonoperative treatment or isolated fixation of fifth metatarsal fracture
 - Discuss correction at time of fifth metatarsal fixation
 - Calcaneal osteotomy
 - First metatarsal osteotomy

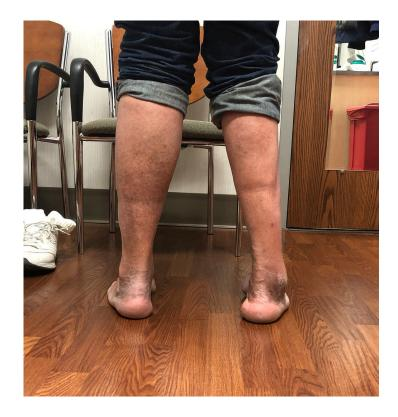

Standing clinical photo showing hindfoot varus of the right foot



Fifth Metatarsal: Imaging

- AP, Oblique and Lateral X-rays
 - Weight bearing if possible
 - Assess associated deformity (Cavovarus)
- Advanced imaging
 - CT scan: Articular involvement
 - MRI: Useful for early detection of stress fractures

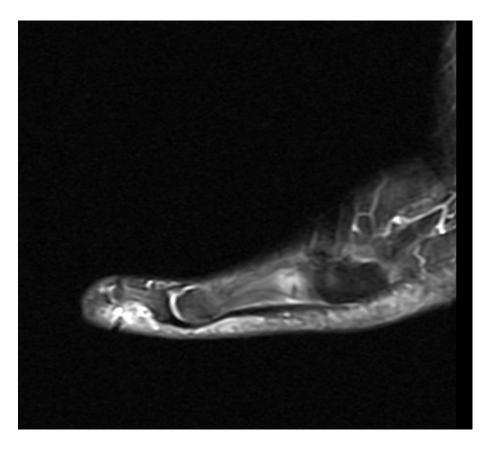

MRI sagittal section demonstrating developing 5th Metatarsal stress fracture



Fifth Metatarsal Nonoperative Treatment

- Spiral fractures (Dancer's fracture) and Zone 1 base fractures
 - Weight bearing as tolerated in a stiff soled shoe vs boot
 - Advance activities at 4-6 weeks based on patient comfort

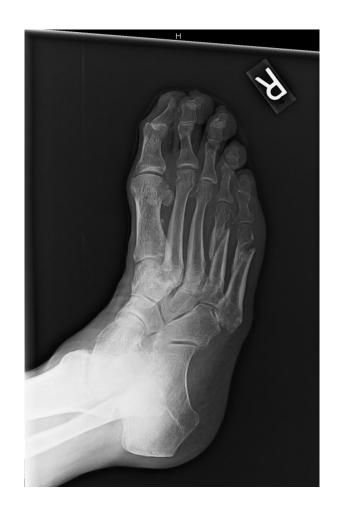



Fifth Metatarsal Nonoperative Treatment

- Zone 2 (Jones fracture)
 - Non weight bearing 6-8 weeks
 - Weight bearing and activities based on radiographic healing

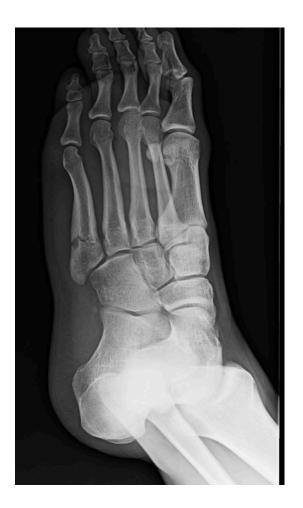



Fifth Metatarsal Nonoperative Treatment

- Zone 3 (Stress fracture)
 - Non weight bearing 8-12 weeks
 - Weight bearing and activities based on radiographic healing

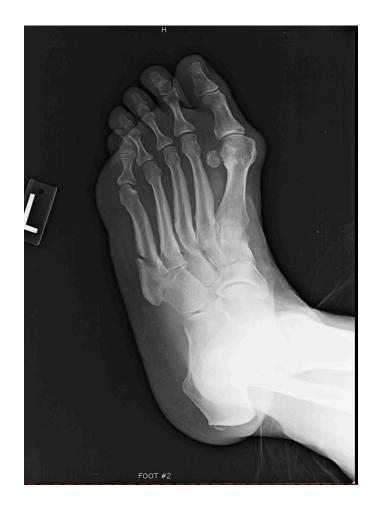



Fifth Metatarsal Operative Treatment

- Indications:
 - Relative: Zone 2 and Zone 3 in collegiate or professional athlete
 - Symptomatic nonunion
- Zone 2 and Zone 3 fractures
 - Acute injury
 - Intramedullary solid screw
 - 4.5 mm or larger
 - Nonunion
 - Open debridement with bone grafting
 - Plate vs screw fixation

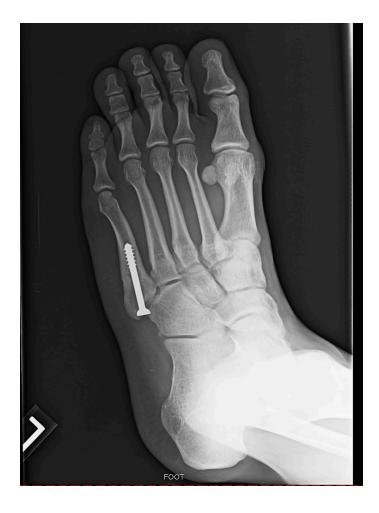



Phalanx Fractures

- Proximal phalanx most commonly injured
 - 5th toe most common location
- Majority can be managed nonoperatively with immediate weightbearing
- Displaced fracture require reduction and taping

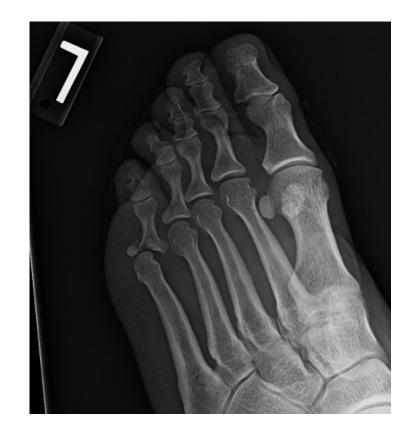



Phalanx Fractures: Operative Indications

- Rare
- Open fractures
- Lesser toes
 - Articular displacement with gross joint instability
- Great toe
 - Articular displacement
 - No defined parameters
 - Greater importance to balance

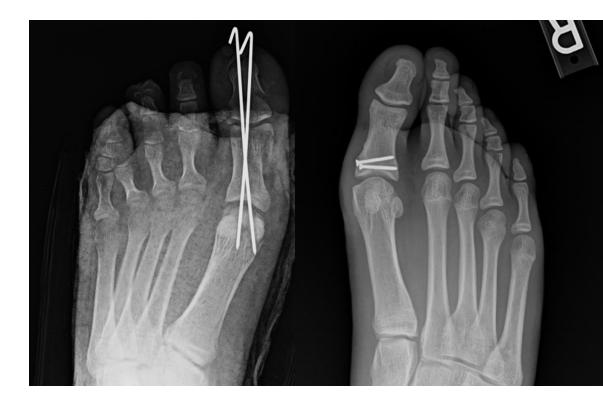



Special considerations: Compartment Syndrome

- Crush mechanism with forefoot injury = highest incidence
 - Thakur et al, JBJS 2012
- Treatment remains controversial
 - Observation vs Fasciotomy
- "Pie Crusting" technique
 - Less morbidity compared with open fasciotomy.
 - Dunbar et al, FAI 2007
 - Less effective at compartment release
 - Lufrano et al, FAI 2019

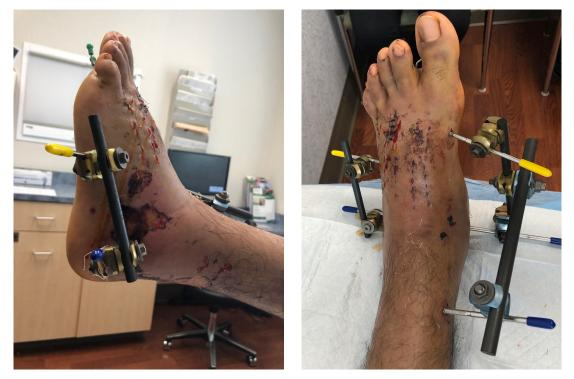

Crush injury with foot compartment syndrome, metatarsal fractures and Lisfranc injury. Treated with pie crusting, external fixation and percutaneous wires **Core Curriculum V5**



Special Considerations: Compartment Syndrome

- Decompressive fasciotomy
- Three incision technique
 - Medial
 - Dorsolateral
 - Dorsomedial
- Manoli and Weber
 - 9 compartments
 - Deep central (calcaneal)*
 - Communicates via tarsal tunnel with deep posterior compartment of leg

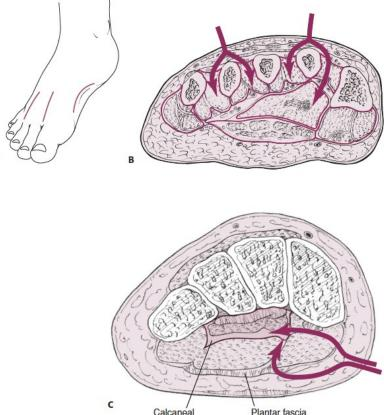

Schildauer TA, Coulibaly MO and Hoffman, MF. Fractures and Dislocations of the Midfoot In: Tornetta P, Ricci WM, eds. Rockwood and Green's Fractures in Adults, 9e. Philadelphia, PA. Wolters Kluwer Health, Inc; 2019. Figure 62-56



Special Considerations: Soft Tissue Management

- Bone/joint stability necessary to assist with soft tissue management
- Temporary bridging plates, Ex fix and/or Wires as needed
- Early Plastic Surgery Intervention
- Early and ongoing discussions of salvage vs amputation

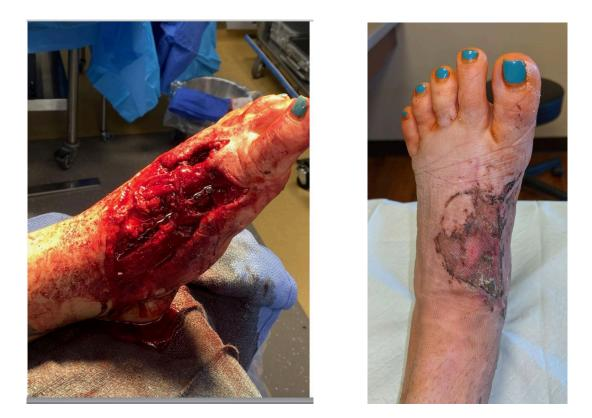

Open foot crush injury treated with bridge plating and limited internal fixation followed by early Plastic Surgery intervention



Summary

- Nonoperative treatment for majority of forefoot fractures
- Weight bearing or stress imaging to rule out instability
- Limited data to drive indications for operative treatment
- Crush injury with forefoot fracture = highest incidence of foot compartment syndrome

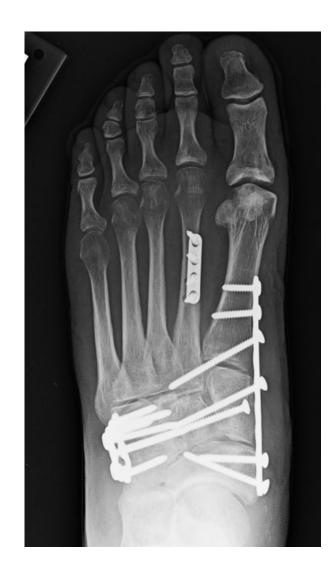



References

- Rammelt S, Heineck J, Zwipp H. Metatarsal fractures. Injury. 2004
- Petrisor BA, Ekrol I, Court-Brown C. The epidemiology of metatarsal fractures. Foot Ankle Int. 2006
- Thakur NA, McDonnell M, Got CJ, Arcand N, Spratt KF, DiGiovanni CW. Injury patterns causing isolated foot compartment syndrome. J Bone Joint Surg Am. 2012
- Dunbar RP, Taitsman LA, Sangeorzan BJ, Hansen ST Jr. Technique tip: use of "pie crusting" of the dorsal skin in severe foot injury. Foot Ankle Int. 2007
- Lufrano R, Nies M, Ebben B, Hetzel S, O'Toole RV, Doro CJ. Comparison of Dorsal Dermal Fascial Fenestrations With Fasciotomy in an Acute Compartment Syndrome Model in the Foot. Foot Ankle Int. 2019
- Schildauer TA, Coulibaly MO and Hoffman, MF. Fractures and Dislocations of the Midfoot In: Tornetta P, Ricci WM, eds. Rockwood and Green's Fractures in Adults, 9e. Philadelphia, PA. Wolters Kluwer Health, Inc; 2019.
- Meinberg EG, Agel J, Roberts CS, Karam MD, Kellam JF. Fracture and Dislocation Classification Compendium-2018. J Orthop Trauma. 2018 Jan;32 Suppl 1:S1-S170.

